



F Gaillard 2009
Radiopaedia.org CC-NC-SA-BY

Lemon Airway assessment method

Source: [Conference Notes 1-24-2018 — ACMC EM \(christem.com\)](http://www.christem.com)

L	Look externally (Facial trauma, large incisors, beard or moustache, large tongue)
E	Evaluate the 3-3-2 rule <ul style="list-style-type: none"> - Incisor distance: 3 FB - Hyoid-mental distance: 3 FB - Thyroid-to-mouth distance: 2 FB
M	Mallampati Score ≥ 3
O	Obstruction : Presence of any condition like epiglottitis, Peritonsillar abscess, trauma
N	Neck Mobility (Limited neck mobility)

L Ankle Xray 1: AP



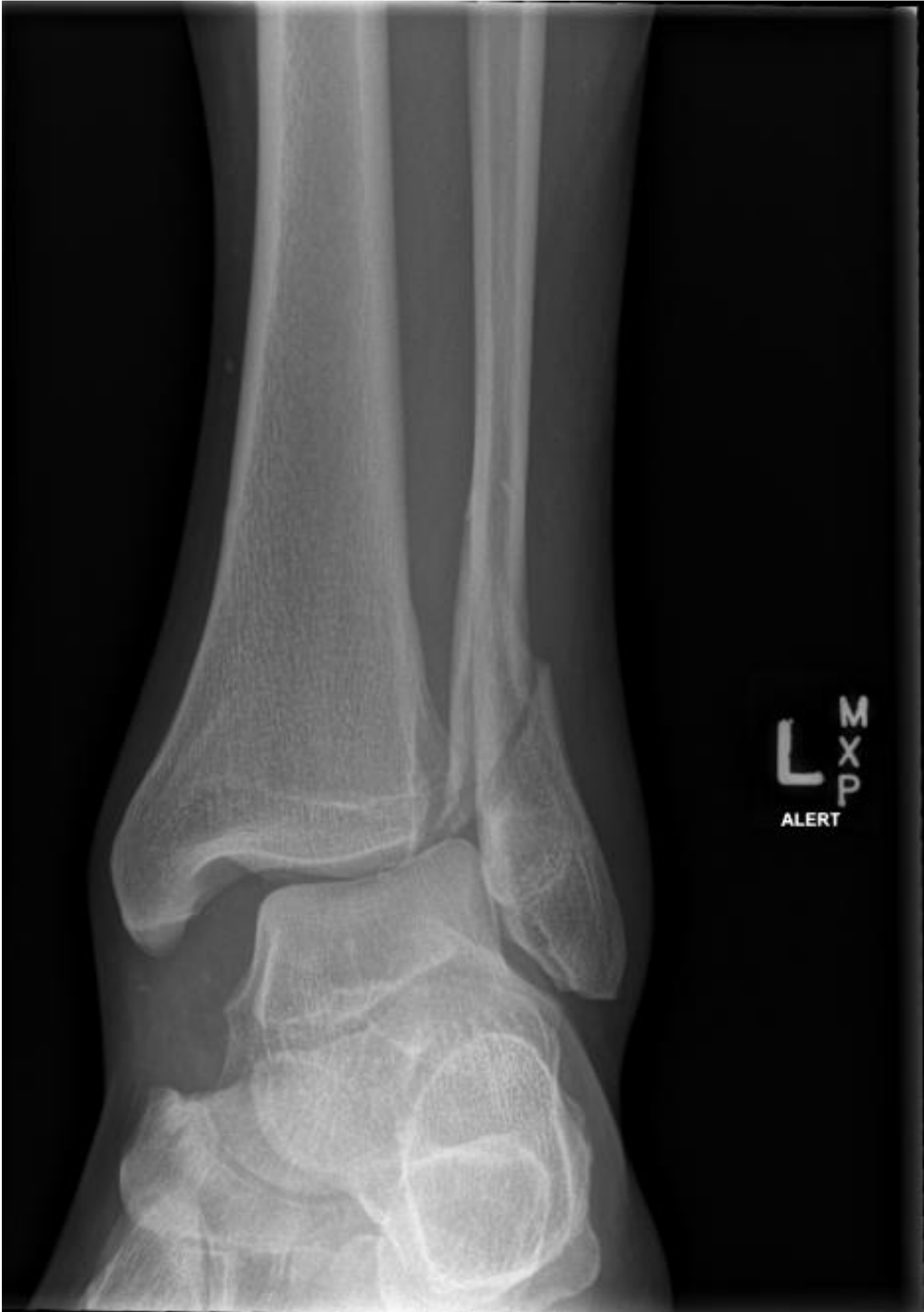

L Ankle Xray 1: Lateral



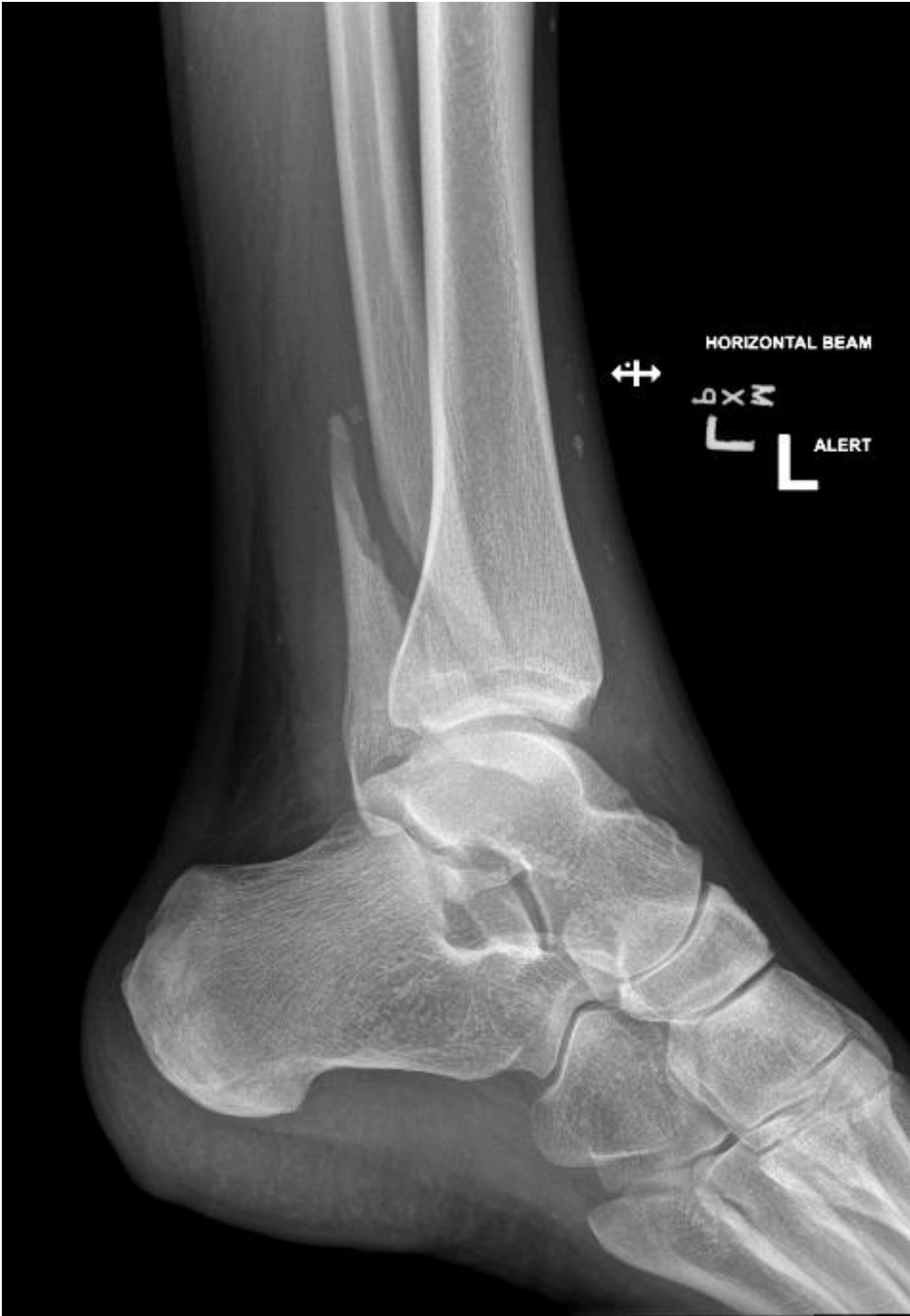

L Ankle Xray 2: AP



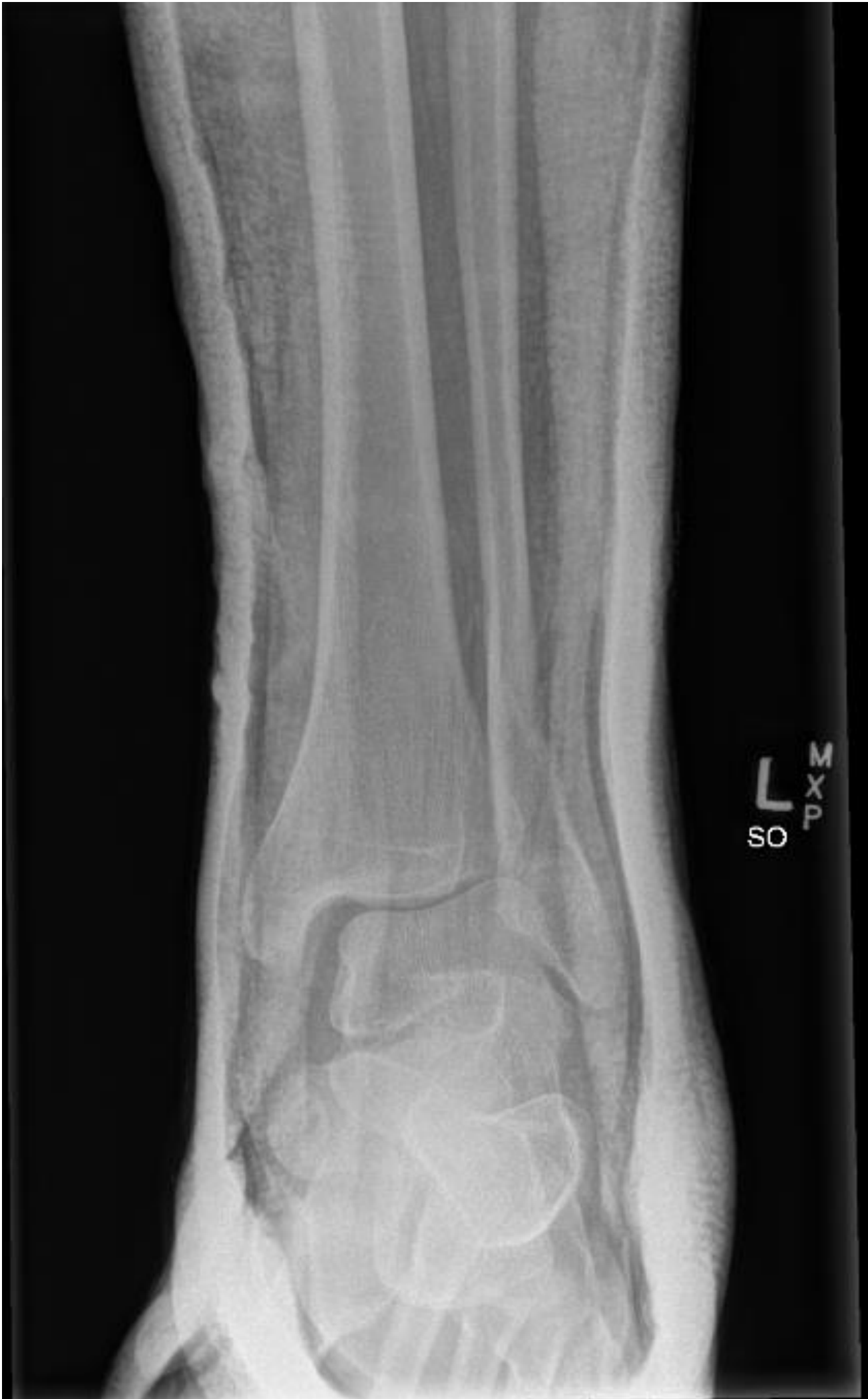

L Ankle Xray 2: Lateral



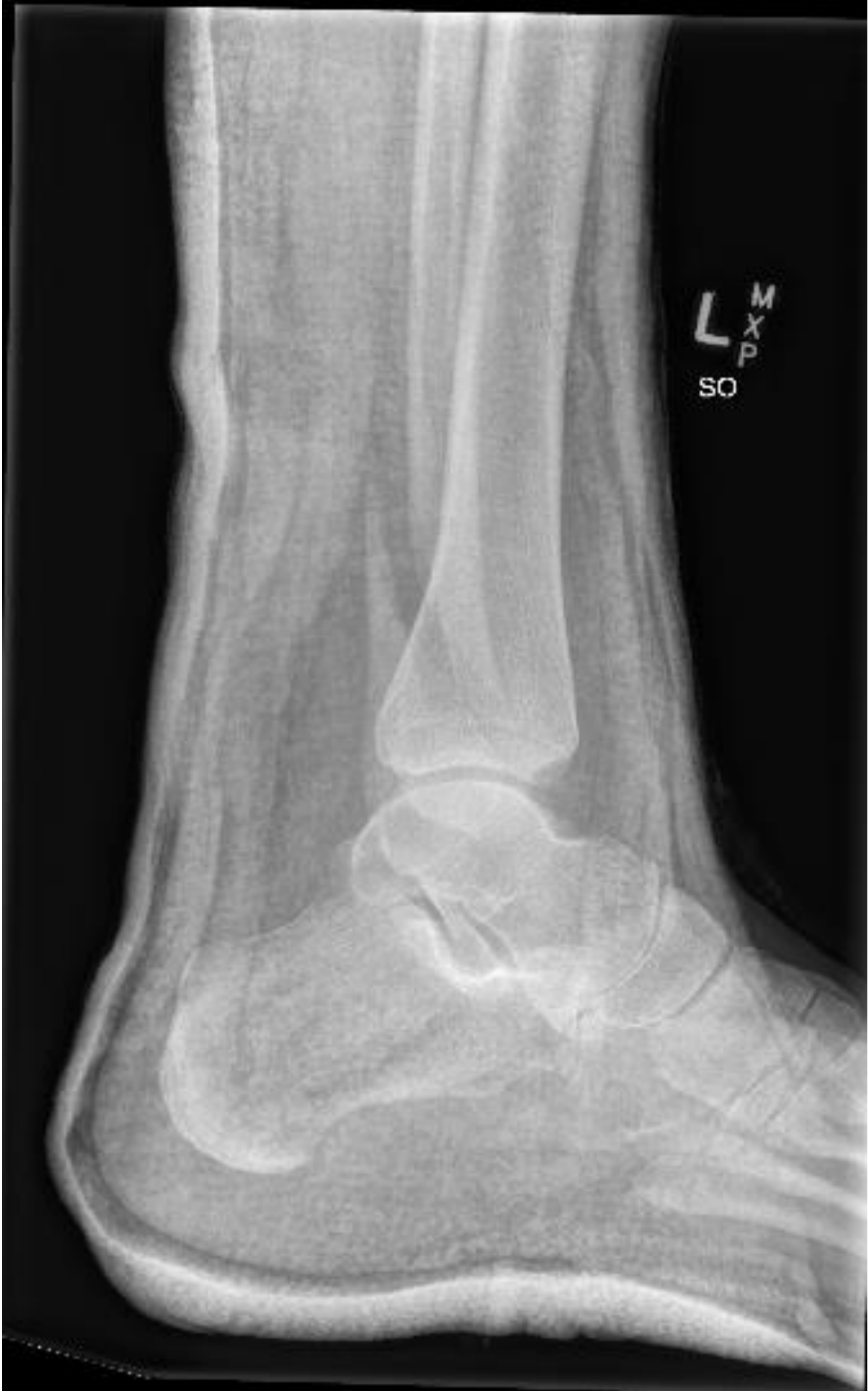

L Ankle Xray 3: AP



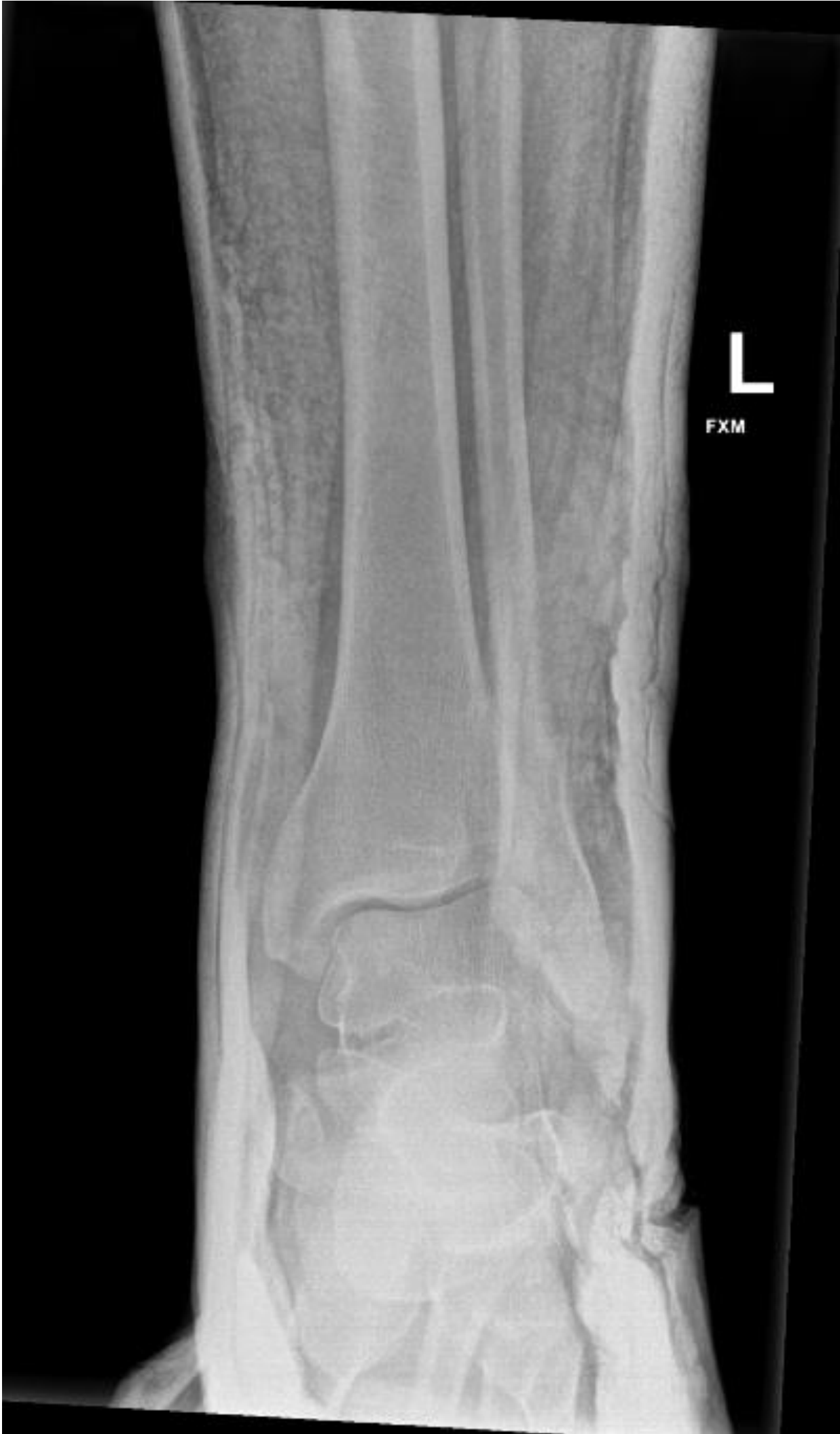

L Ankle Xray 3: Lateral

